What is the best diagnosis?

- A. Merkel cell carcinoma
- B. Chronic lymphocytic leukemia
- C. Diffuse large B-cell lymphoma
- D. Anaplastic Lymphoma K1
- E. Langherans cell histiocytosis

Diffuse Large B-cell Lymphoma

Pearls



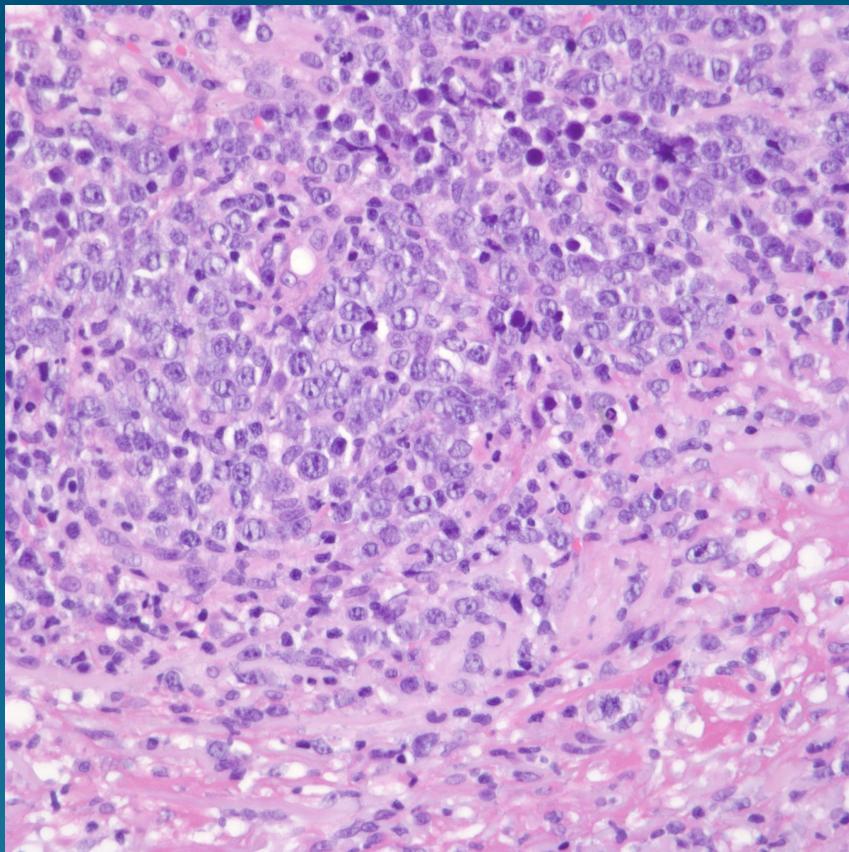

- Diffuse replacement of dermis with large pleomorphic cells with increased mitotic activity
- Grenz zone
- Confirm with IHC stains-B cell+ (CD79a and CD20)
- Rule out Anaplastic lymphoma (CD30+), poorly differentiated carcinoma (CK+) and amelanotic melanoma (S100+)